

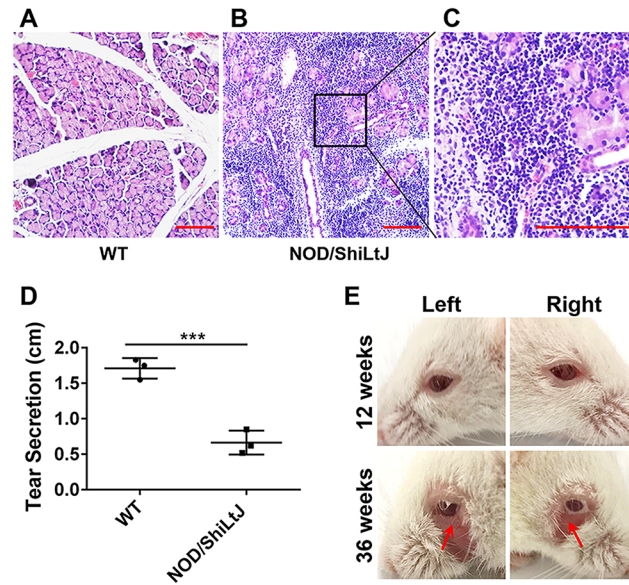


Figure S2. Examination of dry eye symptoms of NOD/ShiLtJ mice. A–C. Hematoxylin and eosin staining of 12-week wild type (A) and NOD/ShiLtJ (B, C) mice LG; WT, wild type; scale bar, 100 μ m. D. Tear volume of 12-week wild type and NOD/ShiLtJ mice; WT, wild type; ***, $P < 0.01$; $n = 3$. E. The condition of 12-week and 36-week NOD/ShiLtJ mice eye orbits (red arrow, decay of the eye orbit).